INICET

Question Paper



aglasem.com

INI CET 2022 (May)

Question Paper

Surgery

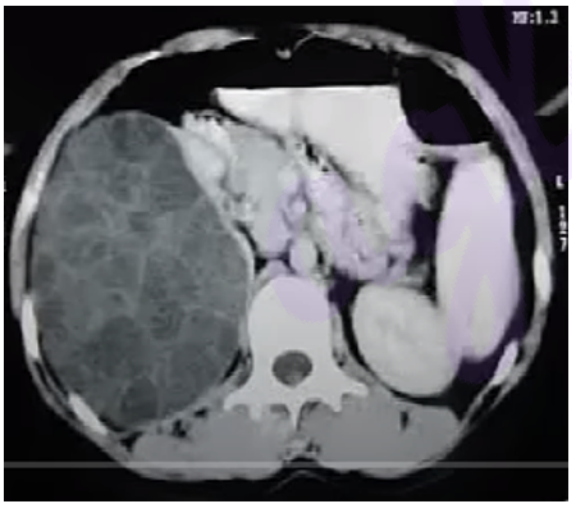
(Based on Memory Recall)

Q1. What is the correct volume of the prostate?

A) 20 cc
B) 50 cc
C) 70 cc
D) 100 cc

Correct answer : A

Q2. State the wrong statement for the picture depicted.



A) FNAC OR Biospy required before surgery.
B) Albendazole is given pre-op
C) Caused by dog tapeworm
D) Leakage of the cyst can cause anaphylaxis

Correct answer : A

Q3. True regarding Frostbite.

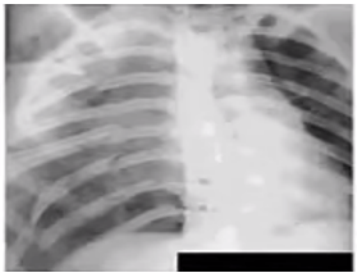
docs.aglasem.com

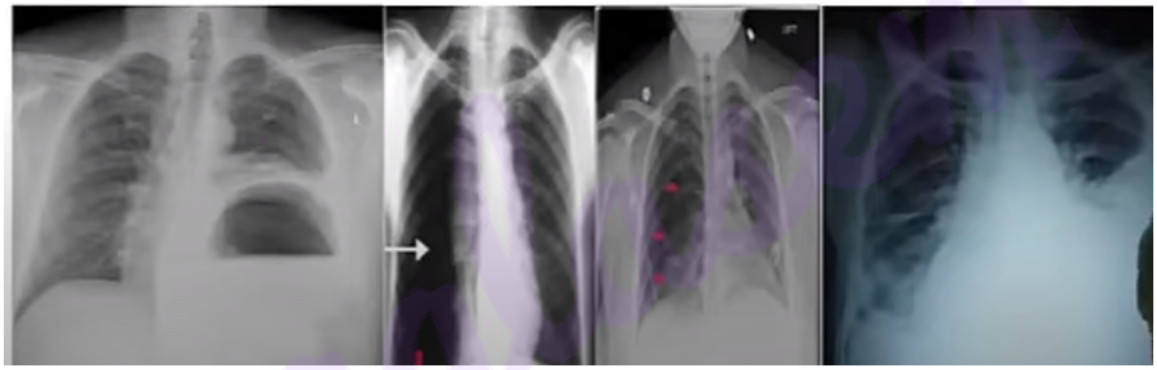
aglasem.com

A) May need amputation in severe cases.
B) Antibiotics have no role.
C) Rewarming not done.
D) Do not dry.

Correct answer : A

Q4. 4X ray given, all the cases of Blunt Trauma chest. In which of them further investigations are required before inserting ICD?





A) Diaphragmatic injury
B) Pneumothorax
C) Flail chest
D) Left sided pleural effusion/hemothorax.

Correct answer : A

Q5. 37 Y female unmarried, nulliparous having regular intercourse, but not on OCPs mother had Carcinoma at 50 years of age. Sister had cancer at 40 years of age. What will you advise as the next step?

A) Stop taking OCP.
B) Do mammography.
C) Genetic counselling for BRCA.
D) Immediate mastectomy.

docs.aglasem.com

aglasem.com

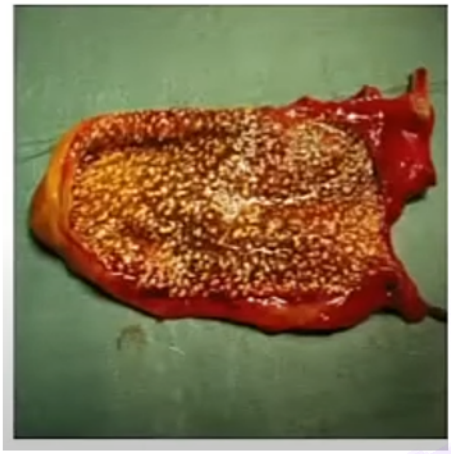
Correct answer : C

Q6. 30 male blunt injury to the abdomen. There was no blood at tip of meatus, Nil urine output after Foley's Catheterization. The next best management foe the patient?

A) SPC
B) Foley's Catheterisation
C) Laparotomy
D) Pelvic packing with B/L Nephrostomy.

Correct answer : C

Q7. Identify the specimen shown below:



A) Straw-berry Gallbladder
B) CA Gall Bladder
C) Cholelithisis
D) Multiple GB Polys

Correct answer : A

Q8. IOC Diagnose this disease?

aglasem
docs.aglasem.com
aglasem.com



A) Endoscopy
B) Mannometry
C) 24 hour ph
D) CECT

Correct answer : B

Q9.Patient of RTA with grade-3 splenic trauma, on nonoperative management in ward. What would be the reason for Laparotomy on the second day of management?

A) Fallin Hb from 12 to 10 gm/dl.
B) Presence of Pneumoperitoneum.
C) Extraperitoneum rupture of bladder.
D) Distended GB

Correct answer : B

Q10. A deep ulcer presented in the figure depicted?

docs.aglasem.com



A) Positive Trendelenberg test.
B) Absent distal pulses.
C) Decreased sensation.
D) Pain on passive movements of the calf.

Correct answer : C

Q11.The correct statements is / are regarding the difference between SSG and full thickness graft?

A) Primary contraction more than SSG
B) Secondary contraction more with SSG.
C) Primary contraction more with full thickness grafts.
D) Secondary contraction more with full thickness grafts.

Correct answer : C

Q12.A 32 year female patient on Tamoxifen after a breast cancer surgery. For around 5 years she was on Tamoxifen. When will she stop Tamoxifen if she wants to conceive?

A) one month before.
B) no need to stop.
C) Just before and conceive.
D) Must continue even at pregnancy.

Correct answer : A

Q13.Which fistulas are more notorious for nutritional complications?

A) Pancreatic fistula
B) Duodenal
C) Colonic

docs.aglasem.com

aglasem.com

D) Distal ileal.

Correct answer : B

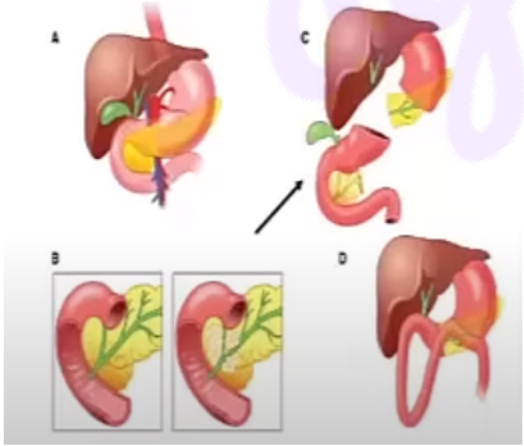
Q14.Which investigations are not commonly used or less significant in the picture depicted?



A) pH monitoring
B) Manometry
C) Upper GI endoscopy
D) Time barium study

Correct answer : A

Q15.Which cancer is being operated on here?



A) Carcinoma GB.
B) CA head of Pancreas.
C) Cholangio-carcinoma.
D) Cancer in the stomach.

docs.aglasem.com

Correct answer : B

Q16.A patient developed loss of sensation at the root of the base of penis after laparoscopic hernia surgery. Which of the following nerves would have been damaged?

A) ILIOHYPOGASTRIC
B) GENITOFEMORAL
C) MCN THIGH
D) LCN THIGH

Correct answer : A

Q17.PSOAS abscess presents as all of the following except?

A) Fluctuant Mass
B) Potts's spine can present as Psoas Abscess.
C) Pain during passive extension of Hip.
D) Haematogenous spread of TB in Immuno-compromised.

Correct answer : A

Q18.Mark the current statement about IBD.

A) Crohn disease has skip lesions
B) Childhood IBD is genetic
C) Chrons is mucosal and UC is transmural.
D) Chrons is curable fully

Correct answer : A

Q19.Most common ectopic tissue found in Meckel's diverticulum is/are type?

1) Gastric
2) Colonic
3) Pancreatic
D) Adrenal4

A) 1 & 2 true
B) 2 & 3 true
C) 1 & 3 true
D) 1 & 4 true

Correct answer : C

docs.aglasem.com

aglasem.com

Q20.Which of the following is not a perineal approach for Rectal Prolapse surgery

A) Wells Surgery
B) Thiersch Surgery
C) Altemeier surgery
D) Delorme surgery

Correct answer : A

aglasem

docs.aglasem.com

aglasem.com