INICET

Question Paper



aglasem.com

INI CET 2022 (May)

Question Paper

Radiology

(Based on Memory Recall)

Q1. A 34 years-old woman landed up in AIIMS emergency after a road traffic accident with GCS-3. She was intubated and sent for NCCT which was found to be normal. What is the most likely diagnosis?

A) SAH
B) EDH
C) Cerebral contusion
D) DAI

Correct answer : D

Q2. A 70 years old male presents with a history of painful limp. There is no history of drug intake or trauma .What is the most likely diagnosis based on the given image?



A) SAH
B) EDH
C) Cerebral contusion
D) DAI

Correct answer : A

docs.aglasem.com

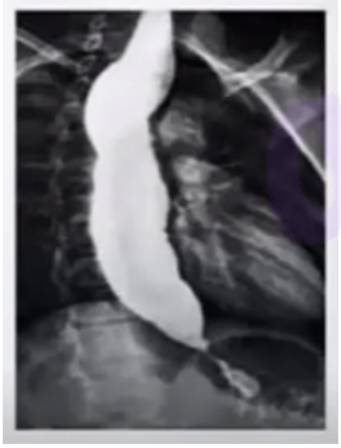
Q3. What is the least useful investigation to confirm the diagnosis of the patient with the following condition?



A) Timed barium swallow
B) UGIE
C) Manometry
D) 24-hr pH monitoring

Correct answer : D

Q4. What is the investigation of choice to confirm the diagnosis of the patient with the following condition?



A) Timed barium swallow
B) UGIE
C) Manometry
D) 24-hr pH monitoring

Correct answer : C

docs.aglasem.com

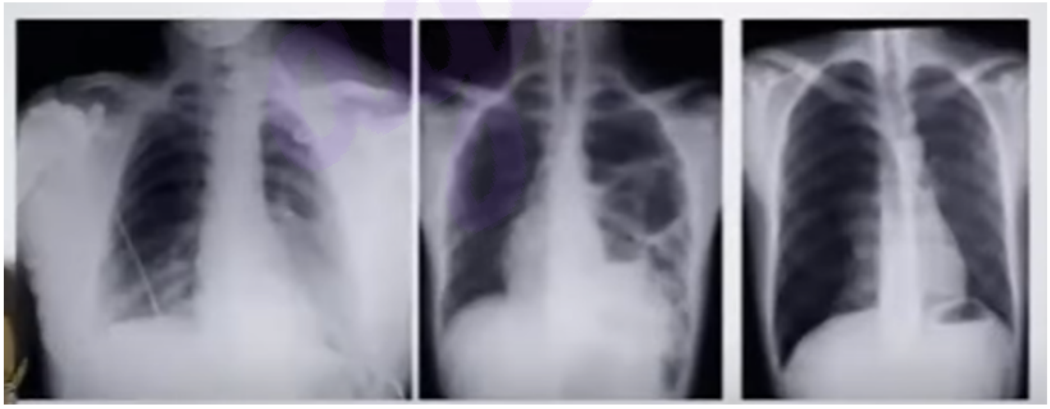
Q5. 30 years old with BMI 18 with progressive difficulty in swallowing in both solids and liquids for 8 months. Barium swallow is shown to you.What other investigation should be done in this patient?



A) UGI endoscopy + Manometry
B) UGIE + CECT
C) UGIE + PET
D) UGIE 24-hr pH monitoring

Correct answer : A

Q6. Following blunt trauma to the chest, the patient presents to the causality. Out of the following radiographs, in which case, will you do further evaluation before putting a chest tube in the patient :



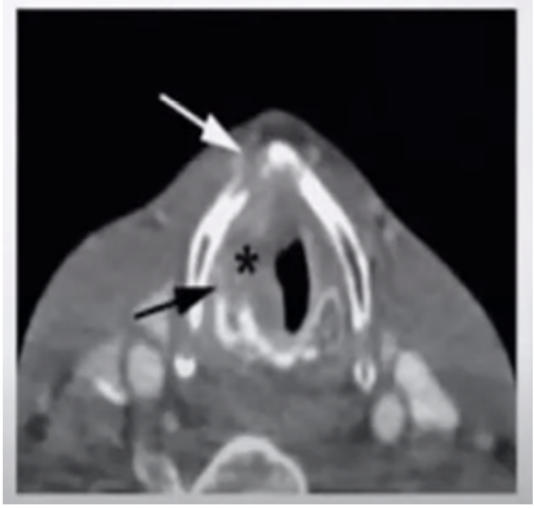
A) Only 1
B) 1 and 2
C) 2 and 3
D) All

Correct answer : B

docs.aglasem.com

aglasem.com

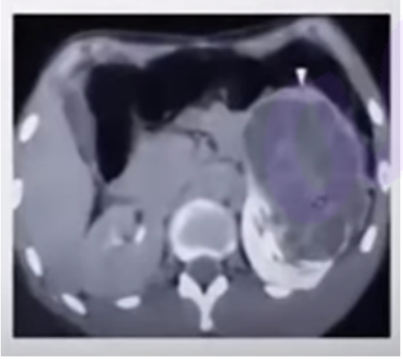
Q7. What is likely staging based on image shown :



A) T1NOMO
B) T2NOMO
C) T3NOMO
D) T4aN1MO

Correct answer : D

Q8. A 34-years old patient with pain in the left flank has presented to the OPD. CT scan was done and shown below. Identify the incorrect statement:



A) A cyst content will cause hypersensitivity if leaked
B) FNAC should be done to confirm diagnosis
C) Albendazole is to be given before performing nephrectomy
D) It's caused by a dog tapeworm

Correct answer : B

docs.aglasem.com

aglasem.com