AGLASEM.COM

NEET PG 2023

QUESTION PAPER



Download PDF

NEET PG 2023

Question Paper

Orthopedics

(Based on Memory Recall)

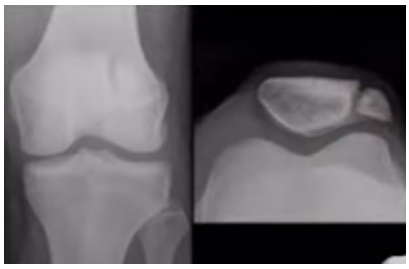
Q1. Identify the deficiency?



A) vitamin D
B) vitamin C
C) vitamin A
D) vitamin E

Correct answer : A

Q2. Shown below is an x-ray of a patient with a history of chronic knee pain. True statement concerning the shown would be :



A) Avulsion fracture : cylinder cast
B) Avulsion fracture : interfragmentary nailing
C) Avulsion fracture : wire fixation

aglasem.com

D) Bipartite patella : X ray other knee

Correct answer : D

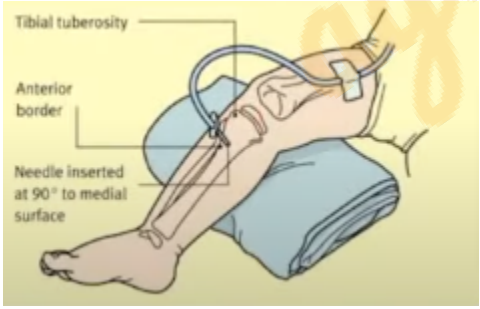
Q3. Fracture at which site in leg will cause failure of dorsiflexion of foot?



A) Lateral malleolus
B) Proximal tibia
C) Proximal fibular neck
D) Tibial shaft

Correct answer : C

Q4. Shown in image is an orthopedic procedure being performed, identify the same -



A) Intraosseous cannulation for fluid therapy
B) Intraosseous abscess drainage
C) Diagnostic biopsy
D) Intraosseous cannulation for pain relief

Correct answer : A

aglasem.com

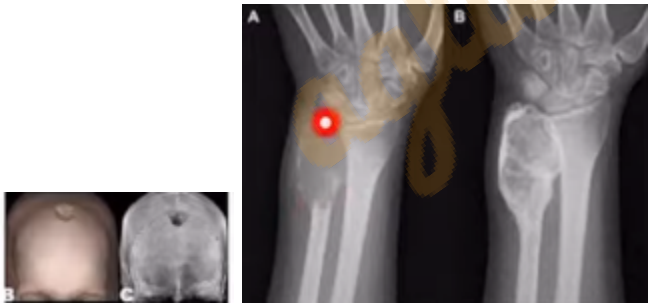
Q5. The most likely diagnosis for the image shown below :



A) Paget's disease
B) Osteogenesis imperfecta
C) Fibrous dysplasia
D) Osteosarcoma

Correct answer : B

Q6. Shown below is an X-ray of wrist with a lesion in a female 25 year old, identify the same



A) Dermoid cyst
B) Osteosarcoma
C) Chondroblastoma
D) GCT

Correct answer : D

Q7. A 65 year old man has come with a history of lower back pain and stiffness safe 3 months. His ESR and CRP levels are raised. He has restrictions of chest movement and

aglasem.com

chest expansion is 3 cm. History of red eyes is also there. The most likely diagnosis from amongst the following would be :

A) Paget's disease
B) Healed TB
C) DISH
D) Ankylosing spondylitis

Correct answer : D

Q8. Correctly matched statement regarding the splint shown in image-



A) Knuckle bender splint ; UNP
B) Dynamic cock up splint; RNP
C) Turn buckle splint; VIC
D) Knuckle bender splint; MNP

Correct answer : B

Q9. A patient complains that he often gets troubled at night during sleep by tingling and numbness that involves his lateral 3 digits. He further explained that symptoms are relieved as he lays his arm and hangs from the bed, correct regarding the condition ?



A) CTS; Froment sign

aglasem.com

B) CTS; Durkan test
C) Guyon canal syndrome; Froment sign
D) Guyon canal syndrome; Durkan test

Correct answer : B

aglasem.com

NEET PG

AglaSem Earn while Learn Program. Send your papers and get paid.
Contact: support@aglasem.com

aglasem.com