AGLASEM.COM

NEET PG 2023

QUESTION PAPER

Download PDF

NEET PG 2023

Question Paper

Medicine

(Based on Memory Recall)

Q1. ECG with tall T waves, which drug can cause such side effects ?

Correct answer : Hyperkalemia and Seirmoboken

Q2. Mid diastolic murmur with a wave prominent in JVP?

Correct answer : TS

Q3. Which Murmur is shown in the figure?

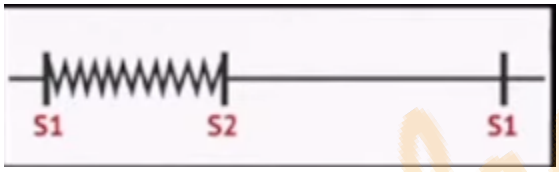

Correct answer :MR

Q4. Patient with arm pain and ptosis, Chest x ray given?

Correct answer : Pancoast tumor

Q5. Chest pain radiating to the interscapular area. BP difference in upper and lower limbs.

Correct answer : Aortic dissection

aglasem.com

Q6. Wernicke encephalopathy-

Correct answer : Alcohol + Ataxia + Nystagmus + B1 deficiency

Q7. SCAD due to vitamin deficiency -

Correct answer :B12 deficiency

Q8. Grave hyperthyroidism -

Correct answer : Antibodies hypothyroidism

Q9. SAH bleed, next step -

Correct answer : Angiography for aneurysm

Q10.Hepatitis B with high viral load -

Correct answer : Tenofovir

Q11. Cement factory worker + Asbestos exposure

Correct answer : Mesothelioma

Q12. Medical treatment for amoebic liver abscess-

Correct answer : Metronidazole

Q13. Sunflower cataract -

Correct answer : Wilson disease

Q14. Fever for 5 days, Platelets are 20000, WBC < 3000., bleeding occurs with BT increases, petechiae present, apt normal. R/O

Correct answer : Dengue

Q15. Resistant hypertension -

Correct answer : Clonidine withdrawal

Q16. Alcoholic man with painful swelling of great toe, uric acid is normal. Synovial fluid increased WBCs. No history of fever trauma or dysuria. Likely cause

aglasem.com

Correct answer : Gouty arthritis

Q17. Child presented with weakness with history of raw egg consumption-

Correct answer : Biotin deficiency

Q18. Pulmonary fibrosis and hypothyroidism due to which drug -

Correct answer : Amiodenase

Q19. Aim of using tPA in MI -

Correct answer : Fibrinolysis

Q20. Laborer with a temperature 105 F in summer days was brought to an unresponsive state. What will be found -

Correct answer : Sweating

Q21. Hypercalcemia found in which cancer -

Correct answer :MC Paraneoplastic syndrome

Q22. Bronchial asthma patient developed thyrotoxicosis with atrial fibrillation -

Correct answer : Diltiazem

Q23. Dialysis disequilibrium syndrome treatment -

Correct answer : I.V.M

Q24. Alcoholic patient with confusion, ataxia and nystagmus. The cause is

Correct answer : Wernicke encephalopathy

Q25. Lateral part of dorsal column injury at cervical region

Correct answer : Proprioception loss at I/L arm

Q26. Elderly female with staring at sky and bradykinesia with lewy body -

Correct answer : PD

aglasem.com

Q27. qSOFA score -

Correct answer : SBP < 100; RR > 32; GCS < 15

Q28. HIV with CD4 less than 150 -

Correct answer : Histoplasma

aglasem.com

NEET PG

AglaSem Earn while Learn Program. Send your papers and get paid.
Contact: support@aglasem.com

aglasem.com