AGLASEM.COM

NEET PG 2023

QUESTION PAPER



Download PDF

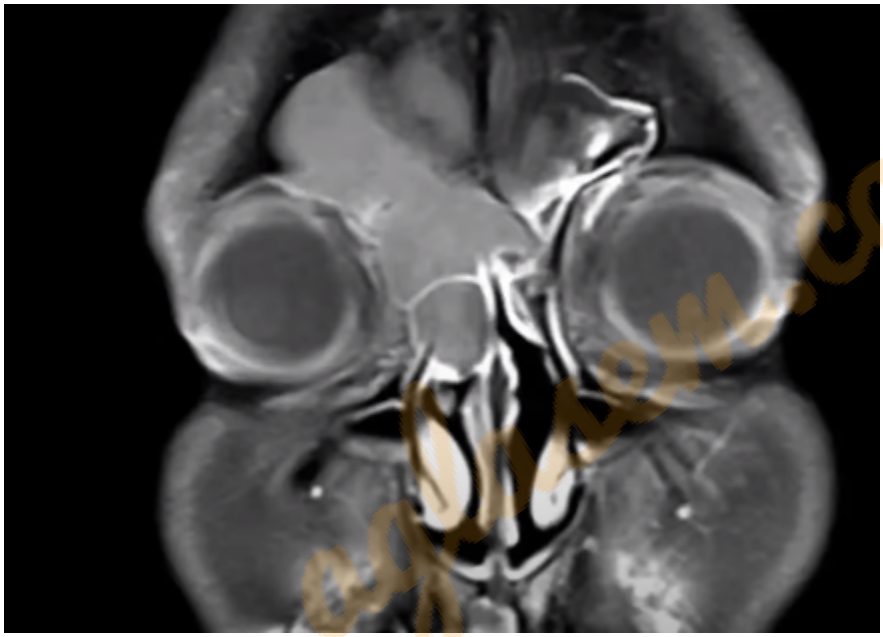
NEET PG 2023

Question Paper

ENT

(Based on Memory Recall)

Q1. A child with a history of trauma 2 years back complaining of swelling over the face and proptosis, study that given scan and comment on diagnosis?



A) JNA
B) Frontal Meningioma
C) Pseudotumor of orbit
D) Ethmoidal Mucocele

Correct answer : D

Q2. 5 year old child complaining of difficulty in swallowing, earache and fever. On examination tons were enlarged bilaterally as shown in the image. Which will never be responsible ?

aglasem.com



A) Auricular Branch of Vagus
B) Greater Auricular
C) Mandibular Nerve
D) Tympanic branch of glossopharyngeal

Correct answer : D

Q3. Which of the following is not an indication of the device shown below :

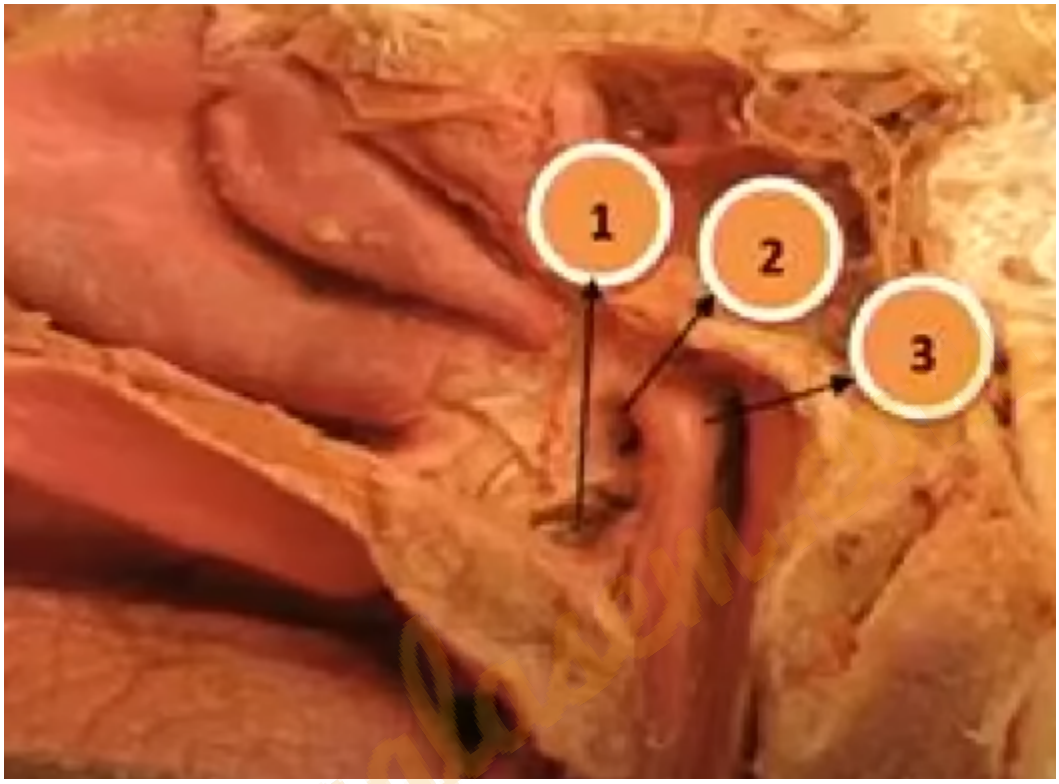


aglasem.com

A) Airway Obstruction
B) Prolonged/Pulmonary Ventilation
C) Pulmonary Toilet
D) Upper airway assessment

Correct answer : D

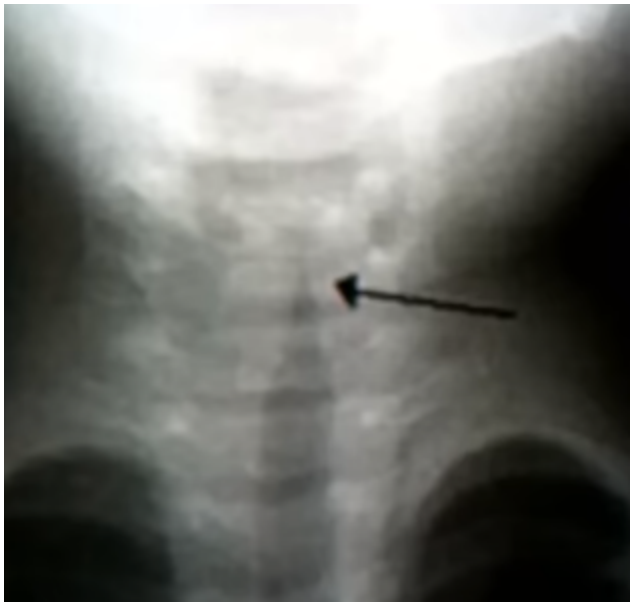
Q4. Identify the structure shown in the image?



A) ET Tube opening
B) Fossa of Rosenmuller
C) Torus tubarius
D) Tubal Tonsil

Correct answer : C

Q5. 6 year old child presents with dyspnoea and low grade fever. On examination dyspnoea was biphasic, study the given X-ray finding and comments on diagnosis?



A) Epiglottis
B) Laryngotracheobronchitis
C) FB
D) Subglottic stenosis

Correct answer : D

Q6. A Student got stuck with open mouth during yawning, which of the muscle is responsible

A) Medial Pterygoid
B) Lateral Pterygoid
C) Orbicularis Oris
D) Masseter

Correct answer : B

Q7. 80 year old patient complaining of a change in voice. On investigation, he was diagnosed with laryngeal carcinoma and underwent surgery. Following laryngeal surgery some intervention was one as shown in the image, identify the intervention ?

aglasem.com



A) Total Laryngectomy
B) Horizontal Partial laryngectomy
C) Percutaneous Tracheostomy
D) Tracheoesophageal prosthesis

Correct answer : D

Q8. Young female complaining of hearing loss, on audiometry assessment rinnes was negative on 256 Hz and 1512 Hz tuning fork but positive rinnes on 1024 Hz, comment on the air bone gap?

A) 15 - 30 dB
B) 30 -45 dB
C) 45 - 60 dB
D) 60 -70 dB

Correct answer : C

Q9. Identify the cancer in this HIV positive patient with CD4 count < 150?



aglasem.com

A) Squamous cell carcinoma
B) Basal cell carcinoma
C) Burkitt's lymphoma
D) Kaposi sarcoma

Correct answer : D

Q10. A Patient presented with progressive growing swelling for last 2 years. On examination it was dense, mobile and nodular as shown in the image below. What is the most likely diagnosis?



A) Parotid gland tumor
B) Jaw tumor
C) Dermoid cyst
D) Sebaceous cyst

Correct answer : A

aglasem.com

AglaSem Earn while Learn Program. Send your papers and get paid.
Contact: support@aglasem.com

aglasem.com