NEET PG 2022

Question Paper

ENT

(Based on Memory Recall)

Q1. A Patient came with Swelling under the ear lobe as shown below in the image. The Swelling was Non-tender & Firm.



What is the most likely Diagnosis?
A. Bezold Abscess
B. Parotid gland Swelling
C. Osteoid Osteoma
D. Deep Cervical Lymph node Enlargement

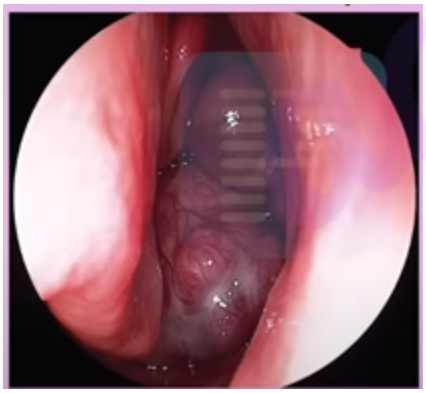
Q2. A Mother brought her 6 years old child to ENT OPD with complaints of recurrent crying & hearing loss. On Otoscopic examination, following findings are Seen identify the diagnosis

docs.aglasem.com



A. Bullouns myringitis
B. Chronic Suppurative Otitis Media (CSOM)
C. Otitis Media with Effusion (OME)
D. Pneumotympanum

Q3. An 18 years old male presented with chief complaint of Recurrent Epistaxis with nasal blockage. On examination, a Polypoidal mass is seen going from nose to nasopharynx, completely occupying the posterior choana as seen in following image. On CT Scan enhanced uptake of Contrast is seen. Most Likely Diagnosis is?



A. Nasopharyngeal Angiofibroma
B. Rhinoscleroma
C. Rhinosporidiosis
D. Antrochoanal Polyp

Q4. An Alcoholic patient presented with white patches in the oral cavity as shown below. What is the most likely diagnosis?

docs.aglasem.com



A. Submucous fibrosis
B. Leucoplakia
C.Erythroplakia
D. Malakoplakia

Q5. Identify the Bone shown in the image?



A. Malleus
B. Incus
C. Stapes
D. None of the Above

Q6. A patient presented with pain which increases while eating food . The patient is now avoiding eating because of his agony. Following image is seen on Xray

docs.aglasem.com



What is the most likely diagnosis?
A. Sialolithiasis
B. Foreign Body
C. Osteoma
D. Submandibular Duct ooo

Q7. A 65 years old patient presented with gradually growing growth besides nose near the medial canthus with ulceration. HPE image is a shown below. What is the most likely diagnosis?
a. squamouUs Cell Carcinoma
b. Basal Cell Carcinoma
c. Nevus
d. Melanoma

Q8. A Patient came to OPD with erythematous (red) neck swelling near clavicle as shown below, which is tender and Pulsatile. What will be the next line of management for this lesion?



A. Needle Biopsy
B. USG Doppler Neck
C. CT Angiography with Percutaneous Intervention

docs.aglasem.com

D. Oral Antibiotics for 7 days

Q9. A patient with damage to basilar membrane presented with high frequency hearing loss. Where is the location of most likely lesion?
A. Modiolus
B. Stria Vascularis
C. Helicotrema
D. Oval Window

Q10. A young male while eating in a restaurant suddenly started experiencing shortness of breath as seen below. What will you do next for this patient?



A. Chest thrust
B. Chest Thrust and Back Slaps
C. Heimlich Maneuver
D. Blindly sweep through the mouth to look for foreign body

Q11. Patient underwent thyroidectomy develops Peri-oral numbness. Further investigation involves?
a. T3, T4, TSH
b. CA, Phosphate, PTH Levels
c. RAI Scan

docs.aglasem.com

d. Reassurance

Q12. A 2 years old Child presented to emergency with respiratory Difficulty. On Chest Xray right side shows hyperinflation of lung with Left side normal. Which of the following is the correct statement?

A. Decreased airentry on particular part of auscultation is suggestive of foreign body

B. Removal by Flexible bronchoscopy is the treatment of choice

C. Complete obstruction at bronchus can cause hyperinflation of lung due to Ball Valve Effect

D. Acute Tracheobronchitis

Q13. A patient presented with Chronic Rhinorrhea, Asthma, Nasal polyps and was diagnosed to be having Samter's Triad. Which of the following drugs is not to be given in the management of this patient?

A. Amoxy-clav

B. Aspirin

C. Clotrimoxazole

D. Cyclosporin

Q14. A Diabetic Patient previously treated for Covid -19 four months ago presented with complaints of loosening of teeth , hemifacial pain. Which of the following tests is to be done on priority basis?

a. Nasal Swab For Mucor

b. Serum Ferritin

c. MRI Head

d. HbA1C

Q15. A patient has stroke 2 days ago presented with slurred speech, Difficulty in closing right eye, with deviation of angle of mouth to left side with drooling of saliva, Unable to puff the face. Which of the following Nerve is involved?

A. 3rd

B. 5th

C. 7th

D. 9th

docs.aglasem.com